SMI

Superb Micro-vascular Imaging

An essential ultrasound tool

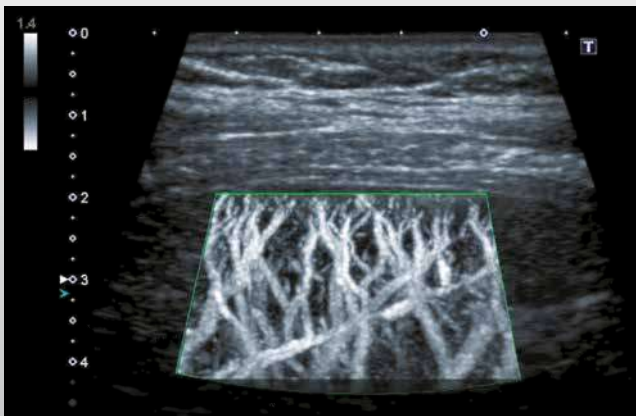

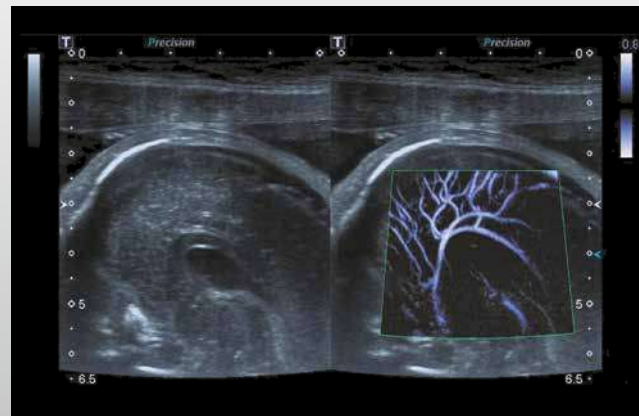

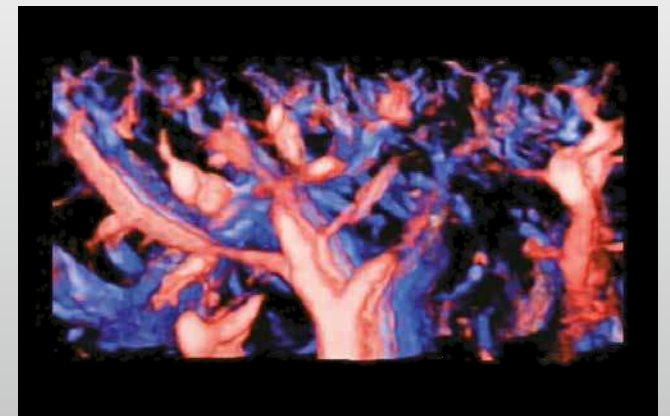

Seeing the unseen with SMI

Superb Micro-vascular Imaging (SMI)

SMI is a technology that expands the range of visible blood flow and provides visualization of low microvascular flow never seen before with ultrasound. Compared to conventional Doppler technologies, the advantages of SMI are high frame rates, high resolution, high sensitivity and less motion artifacts. This gives clinicians a new way to reveal minute vessels, enabling a more effective and accurate diagnosis when evaluating lesions, cysts, inflammatory diseases and tumors. SMI offers an efficient tool for fetal assessment and patient monitoring during treatment phase. SMI optimizes patient throughput and safety by allowing early detection of abnormalities, reducing the number of invasive procedures and use of contrast agents.



While conventional color Doppler (left) is unable to display flow in the smallest vessels, SMI (right) is able to depict the microvascular flow in unprecedented detail.

Principle behind SMI

Traditional color Doppler technologies remove clutter from the background by suppressing low velocity components, resulting in a loss of data and losing visibility of flow in tiny vessels. SMI is a powerful and intelligent algorithm that effectively separates flow signals from overlaying tissue motion artifacts, while preserving even the subtlest low-flow components with unmatched detail and definition. SMI analyzes clutter motion and uses a new adaptive algorithm to identify and remove tissue motion and reveal true blood flow. This results in a high resolution ultrasound image in which minute vessels and low velocity flow can be depicted. All this can be done at high frame rates, not possible with any other Doppler technology.

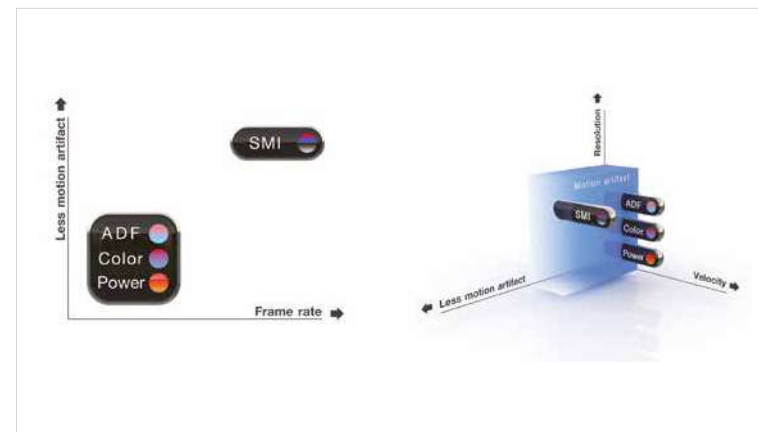

Difference between SMI and conventional Doppler techniques: SMI visualizes slow flow with a higher resolution and at higher frame rates while being less affected by motion artifacts.



Three modes of SMI

SMI has currently three modes available. The monochrome mode (mSMI) reveals the finest vasculature with high sensitivity by removing anatomical background information. Color-coded SMI (cSMI) demonstrates flow and grayscale information with high temporal and spatial resolution simultaneously. With 3D SMI, the entire vascular structure and vessel branching can be visualized.



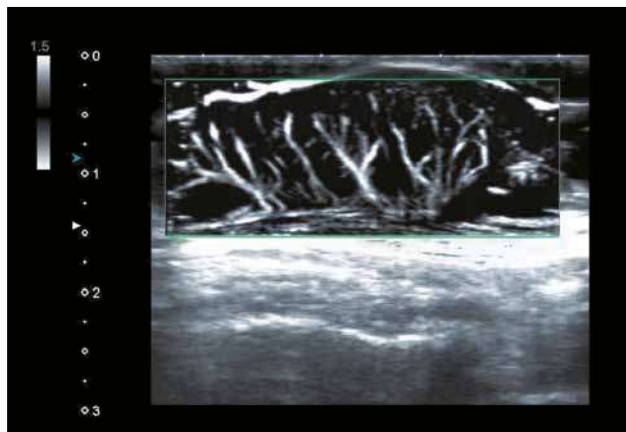

Monochrome SMI (mSMI) visualizing squamous cell carcinoma underneath the facial skin surface.

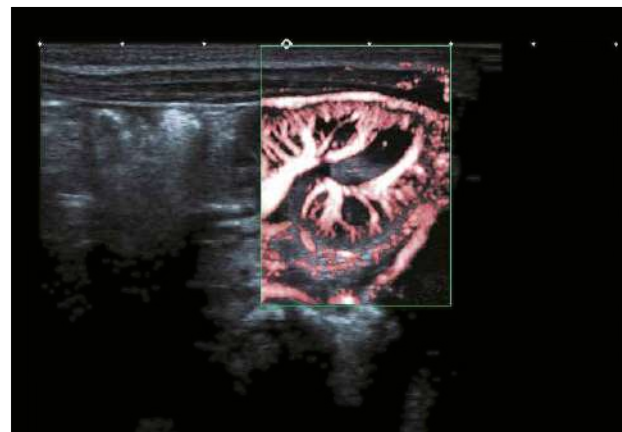

Color-coded SMI (cSMI) reveals minute blood flow inside the kidney of a baby.



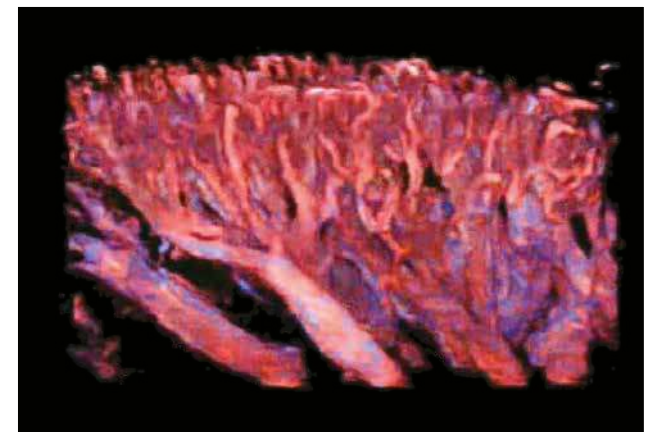

3D SMI image of a normal kidney. Showing each of the vessels separately.

SMI proves to be useful
in many clinical applications
and anatomical regions

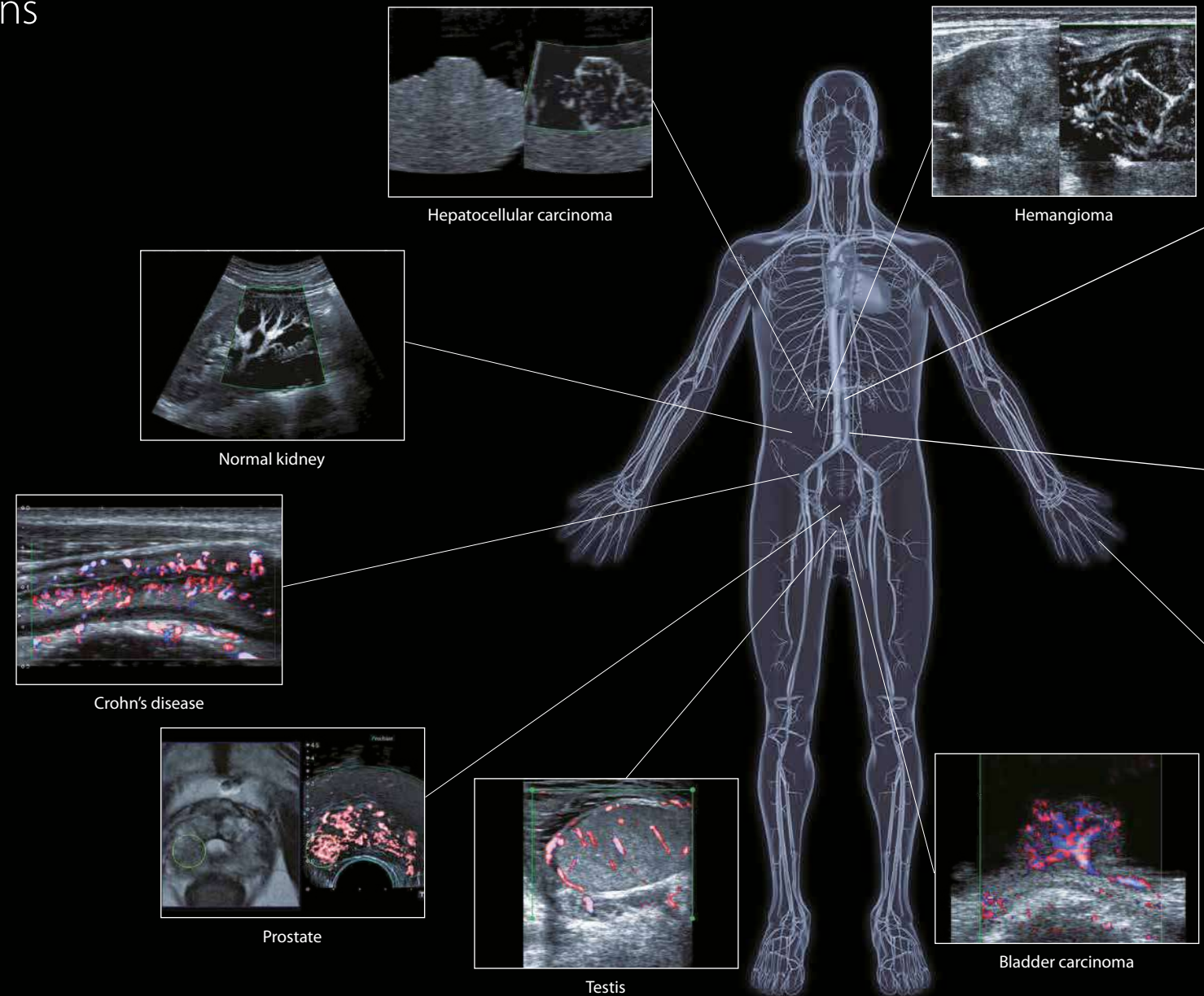

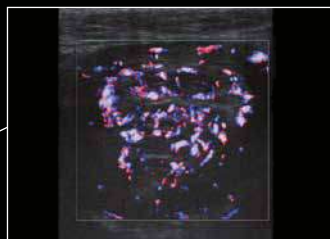

Stomach carcinoma



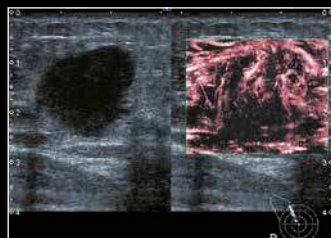

Breast



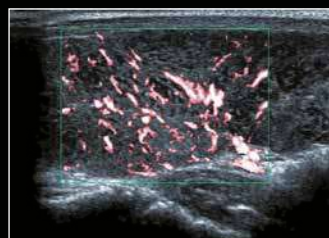

Thyroid



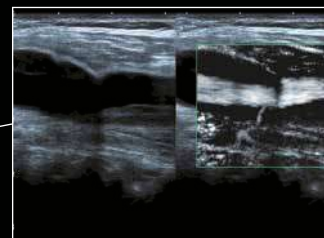

Carotid plaque



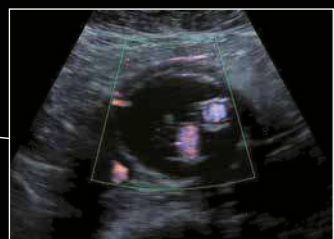

Endoleak



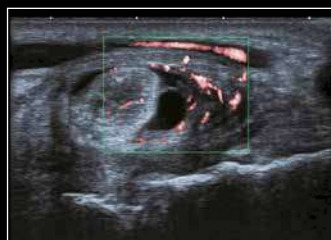

Wrist



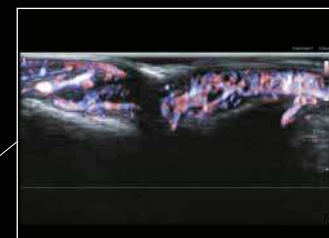

Nail bed



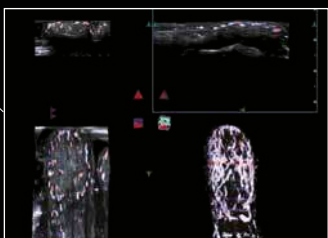

Finger tip



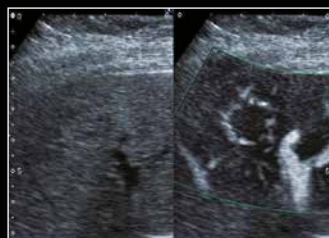

Colon carcinoma



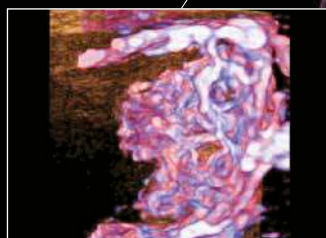

Ovarian tumor



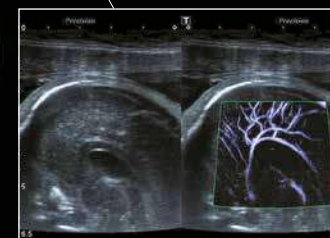

Fetal brain



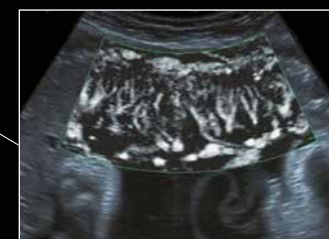

Placenta



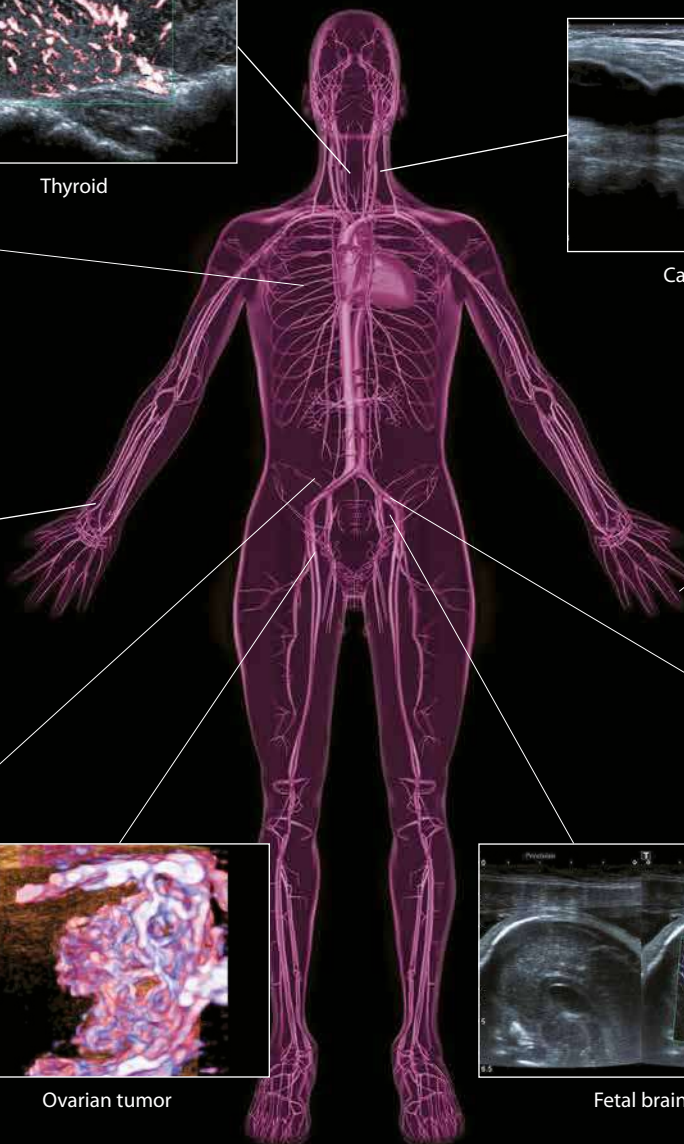

Obstetrics

First trimester scan of the fetal heart

In early stage pregnancy, SMI can already clearly visualize the filling of ventricles and the ventricular outflow tracts. SMI improves the confidence in assessing the fetal heart in the first trimester by a more precise visualization of cardiac structures such as the interventricular septum in the four chamber view (Figure 1), aorta (Figure 2) and branching of the pulmonary artery (Figure 3).

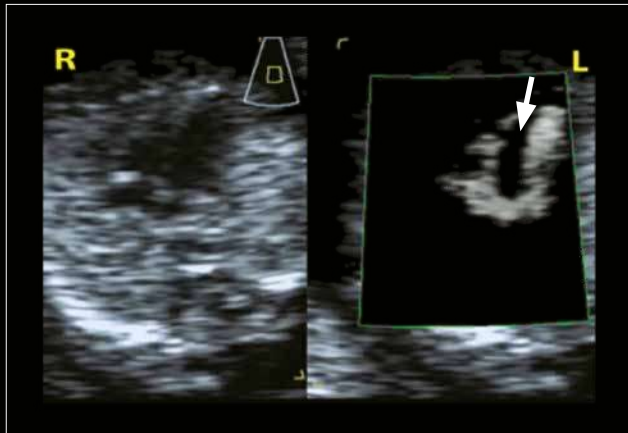

Figure 1. Interventricular septum in 4 chamber view

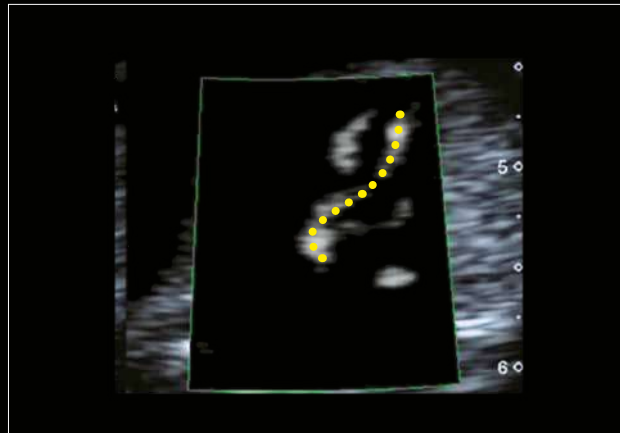

Figure 2. Aorta in 4 chamber view

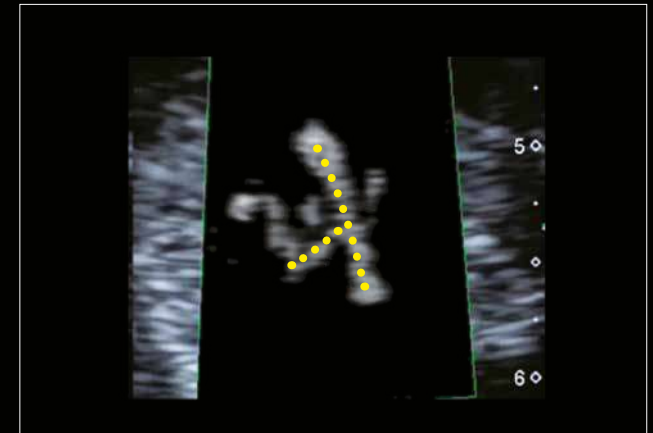

Figure 3. Pulmonary artery

“Assessment of the fetal heart in the first trimester is challenging, even for experienced doctors. For this reason it is important to find ways to improve the visualization of the cardiac structures. This is exactly what SMI does! It shows the cardiac structures in a more clear way.”



Dr. Jader Cruz

Centro Hospitalar Lisboa Central, MAC, Portugal

Obstetrics

Evaluation of placental blood flow

Low velocity placental flow could not be visualized using conventional Doppler techniques, due to artifacts caused by respiratory motion and fetal movement (Figure 1). SMI suppresses these motion artifacts – even at high frame rate – and thus is able to visualize minute placental flow (Figure 2). In a normal placenta, 3D SMI shows high vascularity in the entire villous tree structure (Figure 3). In case of placental insufficiency, nutrients and oxygen supply is low, causing villous atrophy. This can also be confirmed with 3D SMI (Figure 4).

J. Hasegawa and N. Suzuki: SMI for imaging of placental infarction. Placenta. 2016; 47: 96-98



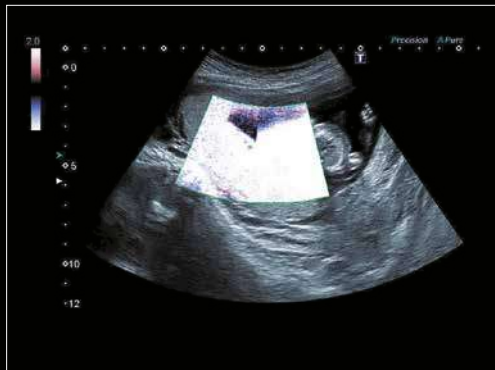

Figure 1. Conventional Doppler (5 fps)



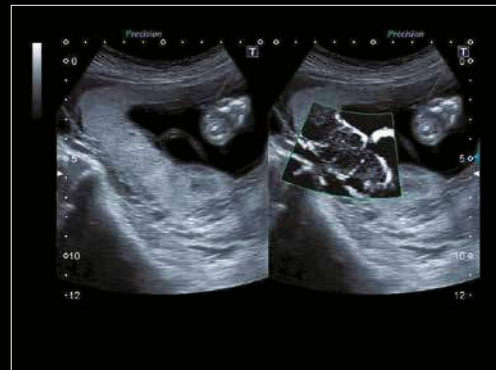

Figure 2. SMI (54 fps)

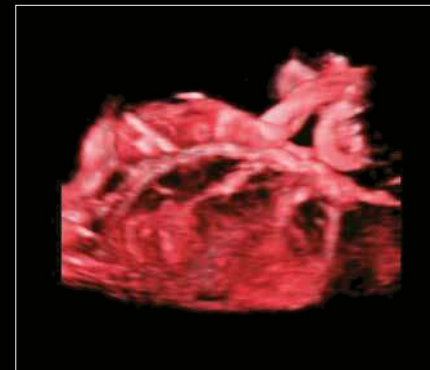

Figure 3. 3D SMI – Normal placenta (30 weeks)

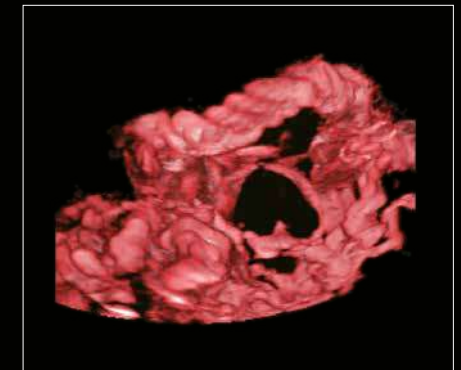

Figure 4. 3D SMI – Placental insufficiency (32 weeks)

“ SMI is a new valuable tool for obstetrics. It can easily distinguish minute placental flow by suppressing motion artifacts that you would normally see. SMI has high potential in the evaluation of placental function and monitoring stunted growth. ”



Associate Professor Junichi Hasegawa

Department of Obstetrics and Gynecology, St. Marianna University School of Medicine, Japan

MSK

Detection of low grade inflammation

Power Doppler remains the gold standard for confirming the presence of an active synovitis in symptomatic patients with arthritides. However, in a proportion of clinically symptomatic joints, vascular flow can only be detected with SMI owing to its greater sensitivity to slow flowing vessels confirming the presence of low grade activity. This has potential to influence clinical management and treatment. In a patient with metacarpophalangeal joint (MCPJ) showing synovial hypertrophy, the minute flow could not be depicted using Power Doppler (Figure 1a). However now with SMI, this can be clearly visualized (Figure 1b). In another patient with MCPJ synovitis, where there is mild equivocal flow detected on Power Doppler, SMI provides better visualization and resolution of the small neoangiogenic vessels (Figure 2a, b) confirming an active synovitis.

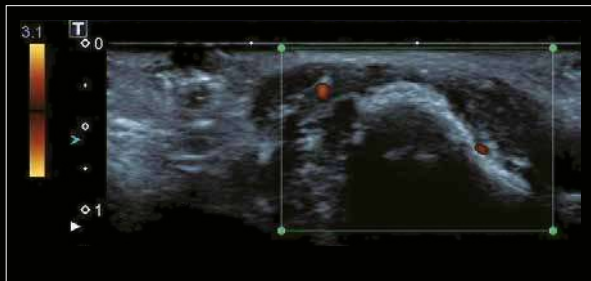

Figure 1a. MCPJ with Power Doppler

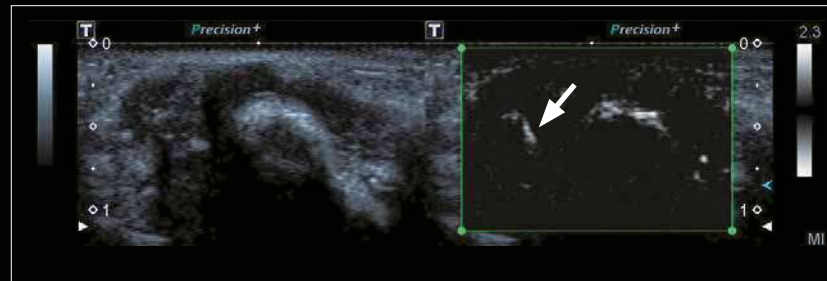

Figure 1b. MCPJ with SMI

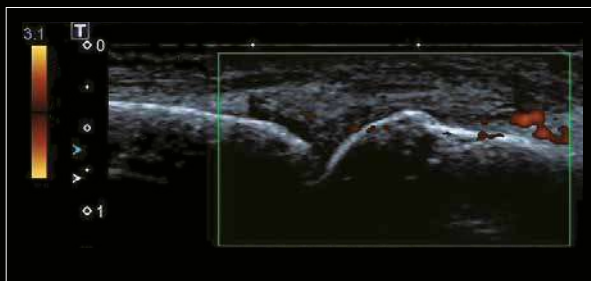

Figure 2a. MCPJ with Power Doppler



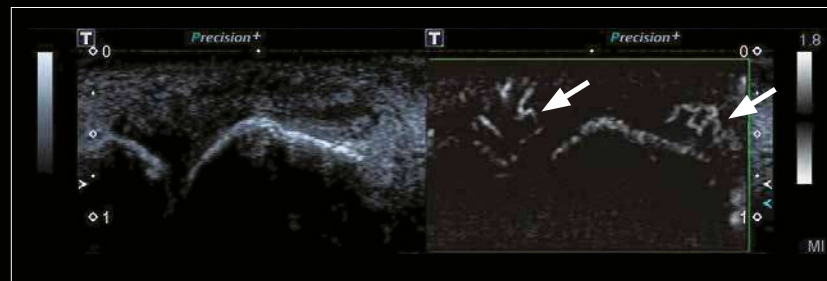

Figure 2b. MCPJ with SMI

“ SMI is a revolutionary Doppler technique which improves the visualization of the microvasculature, but it also allows detection of low grade inflammation in joints and tendons not previously seen with Power Doppler. This could have significant implications for Musculoskeletal Imaging. ”



Professor Adrian Lim

Imaging Department, Imperial College and Healthcare NHS Trust, United Kingdom

Sports Medicine

Staging of progression of tendinitis

Tendinosis has well recognized stages of progression and the presence of neovascularity is a defining factor confirming that it has progressed from the acute reactive phase into the proliferative phase. This has important implications for clinical management in terms of exercise load management and the use of anti-inflammatory medication.

SMI has the advantages for low velocity blood flow and minimal motion artifact, allowing the evaluation of staging of progression of tendinosis (Figure 1). Healing process during the proliferative phase can be examined (Figure 2) and with "Hold" function, detailed vasculature can be constructed (Figure 3).

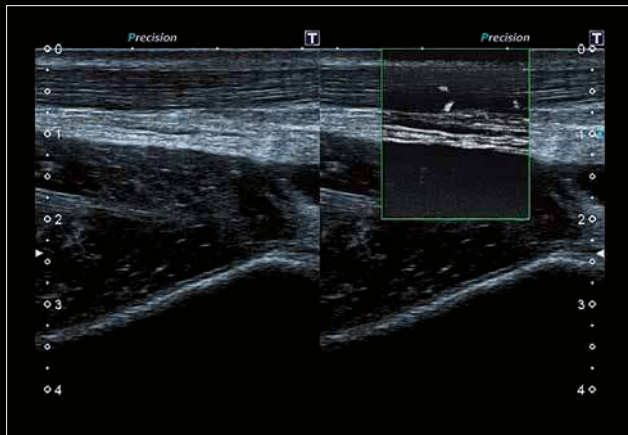

Figure 1. Subtle achilles tendinosis with mSMI



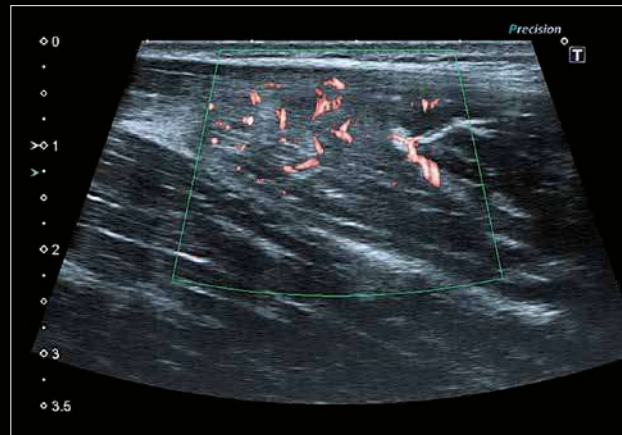

Figure 2. cSMI of healing patellar tendon with advanced proliferative proximal tendinosis



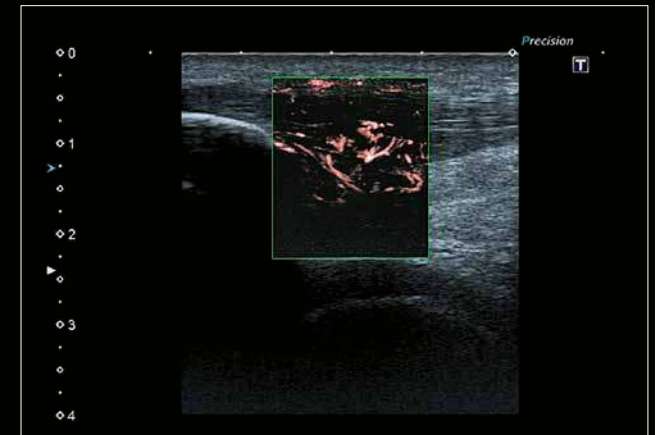

Figure 3. mSMI Hold image of patellar tendon with advanced proliferative proximal tendinosis

“ SMI provides a much clearer and defined outline of the vascular pattern with less movement-related artefact and the facility to employ the “Hold” function allows the vascular tree to be constructed over several seconds whilst the operation holds the transducer in a static position. Building a library of sequential scans is a useful record of progress particularly when managing a chronic injury such as tendinitis. ”



Dr. Steve McNally

Head of Football Medicine and Science, Manchester United, United Kingdom

Cardiovascular

Endovascular aneurysm repair of abdominal aortic aneurysms

The residual aneurysm sac and patency of the limbs of the stent graft were assessed with both color Doppler and SMI in both the transverse and longitudinal planes. Particular attention was paid to anechoic areas within the residual aneurysm sacs, looking for any potential endoleaks. Figure 1 shows obvious endoleak with cSMI. Figure 2 shows the same endoleak with mSMI. The mSMI image demonstrates the endoleak more extensively than is seen with cSMI and it is more clearly depicted.

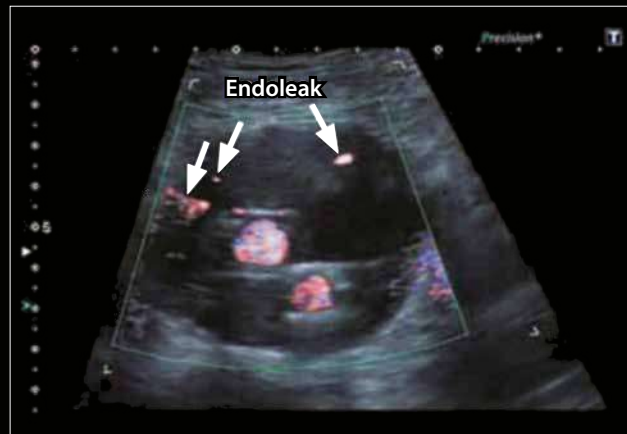

Figure 1. cSMI

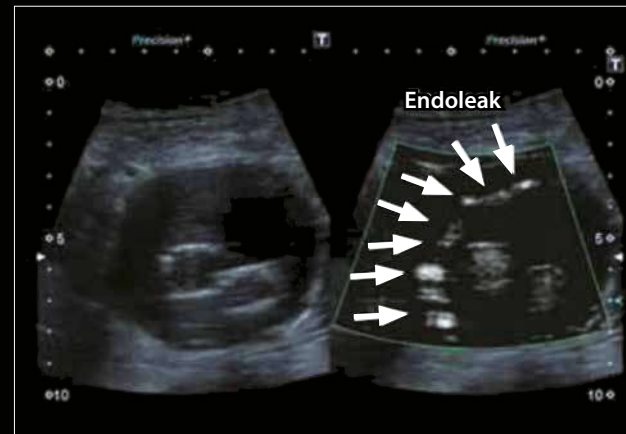

Figure 2. mSMI

“ SMI is an effective tool for the detection of endoleaks in an EVAR surveillance programme. SMI outperforms CDUS in the detection of endoleaks. It appears at least as sensitive as CTA in the detection of endoleaks and has several advantages over the use of CEUS. I believe SMI is a safe tool for use in EVAR surveillance and further studies are warranted to test the sensitivity of SMI compared with CEUS. ”



Professor Neil Pugh
Cardiff and Vale University Health Board, United Kingdom

Cardiovascular

Carotid plaque neovascularization

Neovascularization inside carotid plaque is recently considered to be one of the causes for stroke. As of today CEUS is regarded as the only method for detecting carotid plaque neovascularization. SMI can detect minute, low-velocity flow such as the neovascularization without ultrasound contrast media.

Figure 1a and Figure 1b show the short axis views of an asymptomatic carotid plaque. Both CEUS and SMI detected flow signal inside the plaque at the same location.

In the carotid artery on the other side (Figure 2), neovascularization could be confirmed by either CEUS or SMI.

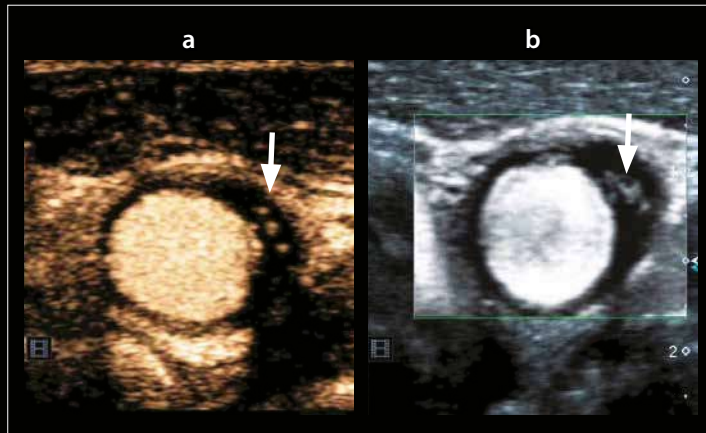

Figure 1. Short axis view of asymptomatic carotid plaque with CEUS (a) and SMI (b)

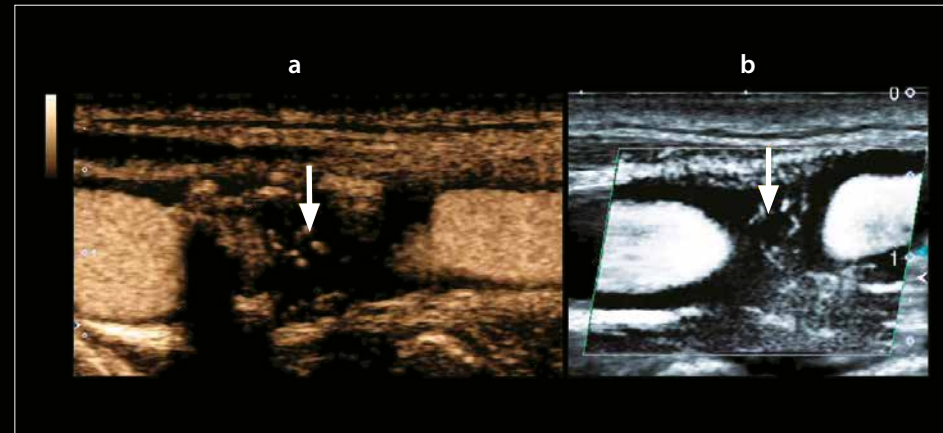

Figure 2. Long axis view of carotid plaque with CEUS (a) and SMI (b)

“ Until now, CEUS was the only way to evaluate plaque characteristics and neovascularization. I am expecting SMI to become the new standard for screening carotid plaque, because SMI has the same capability to detect neovascularization as CEUS, but without the need to inject contrast media, saving time and costs. ”



Dr. Kazumasa Oura

Research Associate, Department of Neurology and Gerontology, Iwate Medical University, Japan

Abdomen

Lesion characterization with CEUS

An indeterminate, hypervascular liver mass was detected with CT/MRI examination in a young female patient. Conventional color Doppler (Figure 1) shows insufficient details for characterization. Even with CEUS, the vasculature inside the mass was not clear during the arterial phase (Figure 2). CEUS and SMI combined can acquire more sensitive images based on the increased signal from traveling microbubbles. A typical spoke-wheel pattern that indicates the present of a focal nodular hyperplasia (FNH) can now be clearly observed (Figure 3), even after the arterial phase. This eliminates the need to perform a biopsy or surgery.



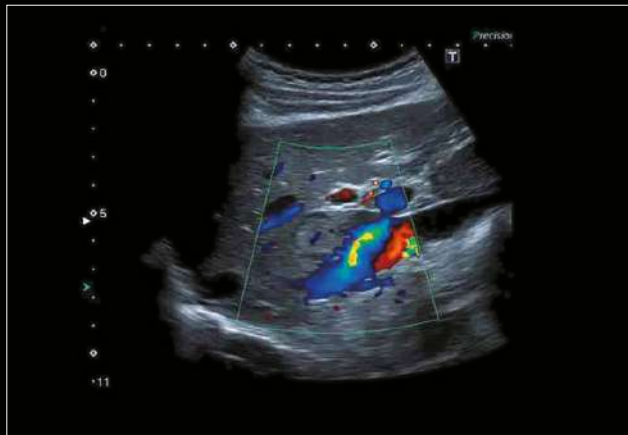

Figure 1. Conventional color Doppler

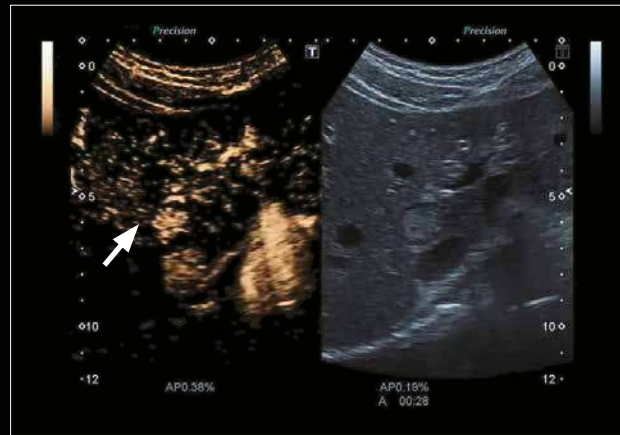

Figure 2. CEUS

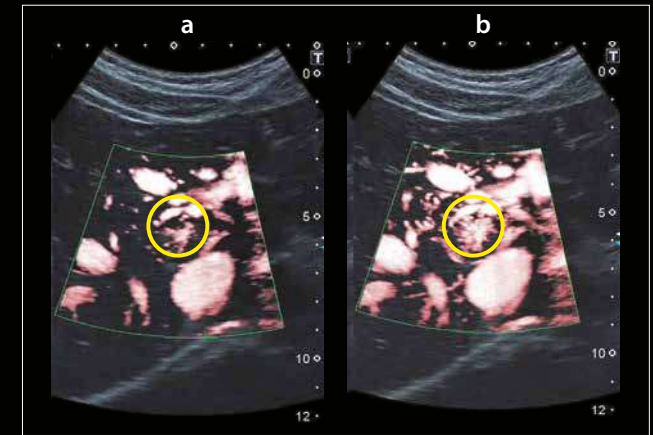

Figure 3. SMI with CEUS after 1min 48s (a) and 1min 50s (b)

“CEUS is an excellent method for liver tumor characterization. However, at late phase, the observation of vasculature becomes difficult due to perfusion in the parenchyma. With SMI we can now visualize each bubble traveling at low velocity inside minute vessels, but at the same time exclude perfusion in the parenchyma. SMI gives more confidence in making the right diagnosis.”



Professor Jean-Michel Correas

Department of Adult Radiology, Necker University Hospital, France

Abdomen

Cavernous transformation of the portal vein

On the grayscale images from a 17 year-old boy, a portal vein deformity was observed but the abnormality was not clearly delineated by using conventional color Doppler due to overpainting (Figure 1). cSMI revealed that the portal vein was composed of several small vessels instead of one portal vein (Figure 2). By using mSMI with a higher frequency transducer (Figure 3), tiny vessels composing the portal vein were delineated. In addition, 3D SMI (Figure 4) could clearly show the cavernous transformation of the portal vein.



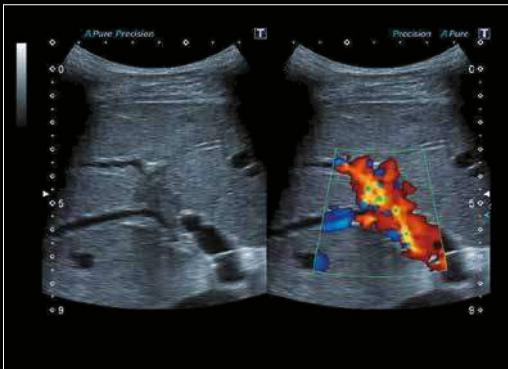

Figure 1. Conventional color Doppler

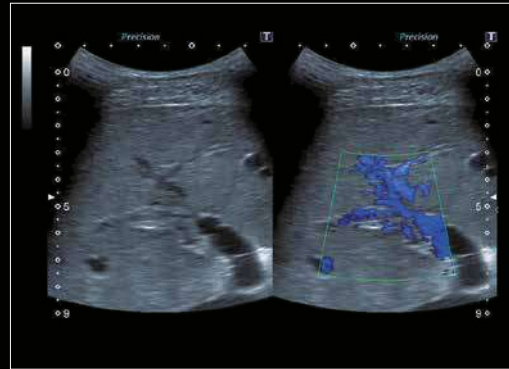

Figure 2. cSMI

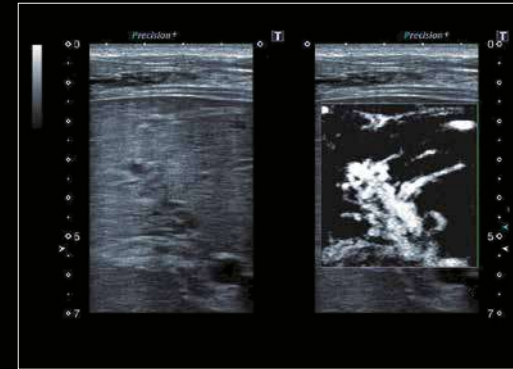

Figure 3. mSMI

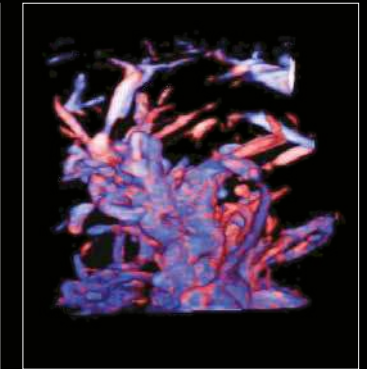

Figure 4. 3D SMI

“ With conventional color Doppler, large diameter vessels and high velocity blood flow can be visualized, including display of flow direction. SMI can detect low velocity flow in minute vessels, resulting in a more accurate diagnosis. With 3D SMI, the entire structure in an area of interest can be visualized, potentially allowing more effective surgical planning and treatment evaluation. ”



Professor Jiro Hata

Department of Endoscopy and Ultrasound, Kawasaki Medical School, Japan

Pediatrics

Vesicoureteral reflux (VUR) in children

X-ray cystography is the common method to detect vesicoureteral reflux from the bladder into the kidney. Cystograms are frightening for children since bladder catheterization is invasive and sedation is generally not offered in order to see more physiologic voiding patterns. Figure 1 shows an example of flow detected within the renal pelvis of a pediatric kidney using SMI. This case was a young patient being treated for a urinary tract infection (UTI). No anatomical anomalies were found to explain a predisposition to UTI, but SMI detected urinary flow in the renal pelvis toward the collecting system of the kidney, instead of into the bladder. Figure 2 demonstrates how SMI visualizes the reversed flow in the ureter. Figure 3 shows how the “swirl” sign in the renal pelvis can easily be observed using SMI.

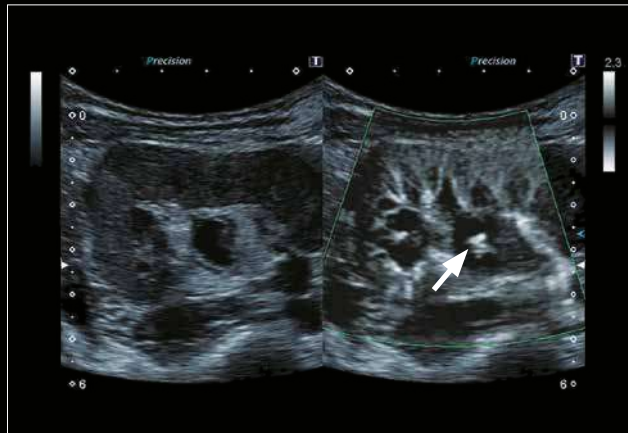

Figure 1. VUR detected within the renal pelvis



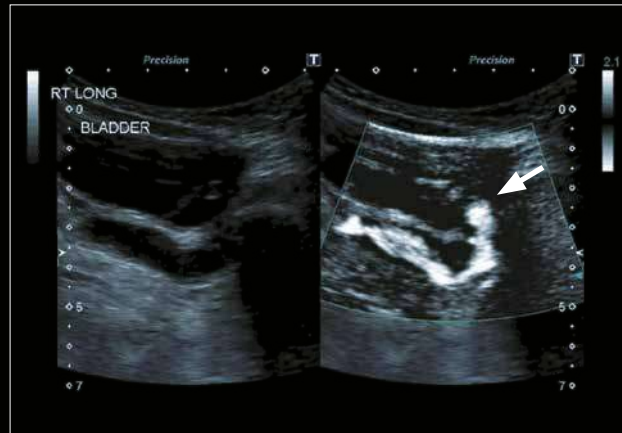

Figure 2. Reversed flow detected in the ureter

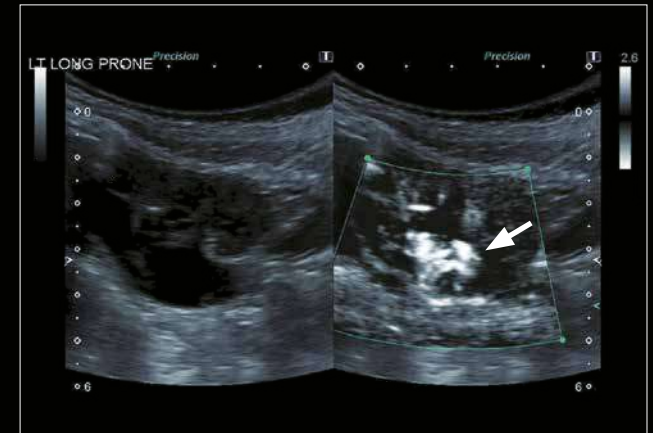

Figure 3. “Swirl” sign in renal pelvis

“ SMI provides a non-invasive and pain-free method for detecting vesicoureteral reflux in young patients. In addition, SMI offered a more rapid diagnosis and does not require radiation exposure to young patients, as compared with cystography. ”



Professor Sara M. O'Hara

Department of Radiology and Medical Imaging, Cincinnati Children's Hospital Medical Center, U.S.A.



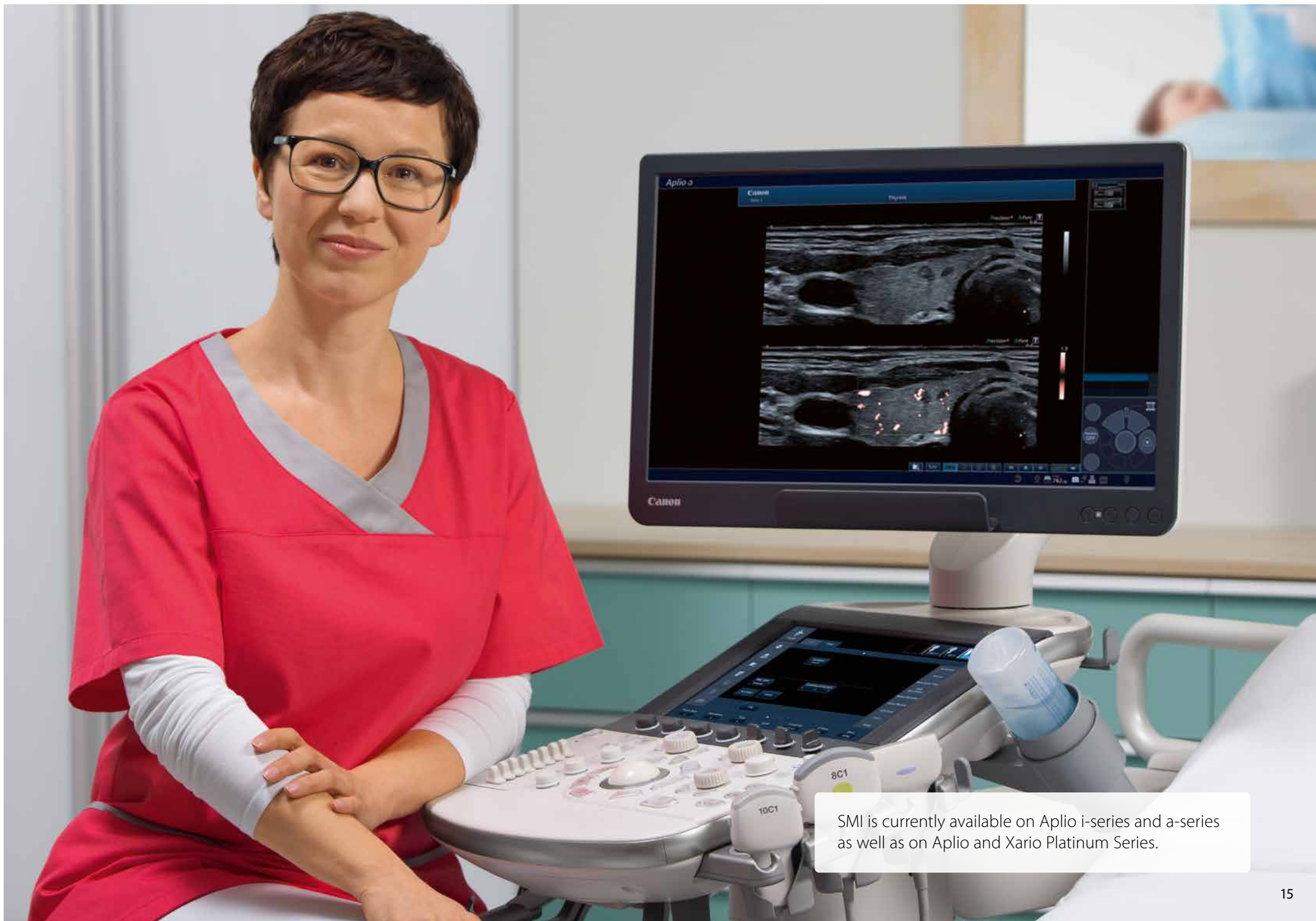

SMI is currently available on Aplio i-series and a-series as well as on Aplio and Xario Platinum Series.



CANON MEDICAL SYSTEMS EUROPE B.V.

<https://eu.medical.canon>

©Canon Medical Systems Corporation 2016-2020. All rights reserved.
Design and specifications are subject to change without notice.
MCAUS0265EC 2020-10 CMSE/Printed in Europe

Canon Medical Systems Corporation meets internationally recognized
standards for Quality Management System ISO 9001, ISO 13485.

Canon Medical Systems Corporation meets the
Environmental Management System standard ISO 14001.

Aplio and Xario are trademarks of Canon Medical Systems Corporation.

Disclaimer: Some features presented in this brochure may not be
commercially available on all systems shown or may require the purchase
of additional options. Please contact your local Canon Medical Systems
representative for details.

Made For life